



MORGUE MORTICIA



FIG. 1—(A) *The exact position of the deceased, inside the elevator as photographed during scene investigation.* (B) *Detail showing neck compression by the ladder (Case 1).*



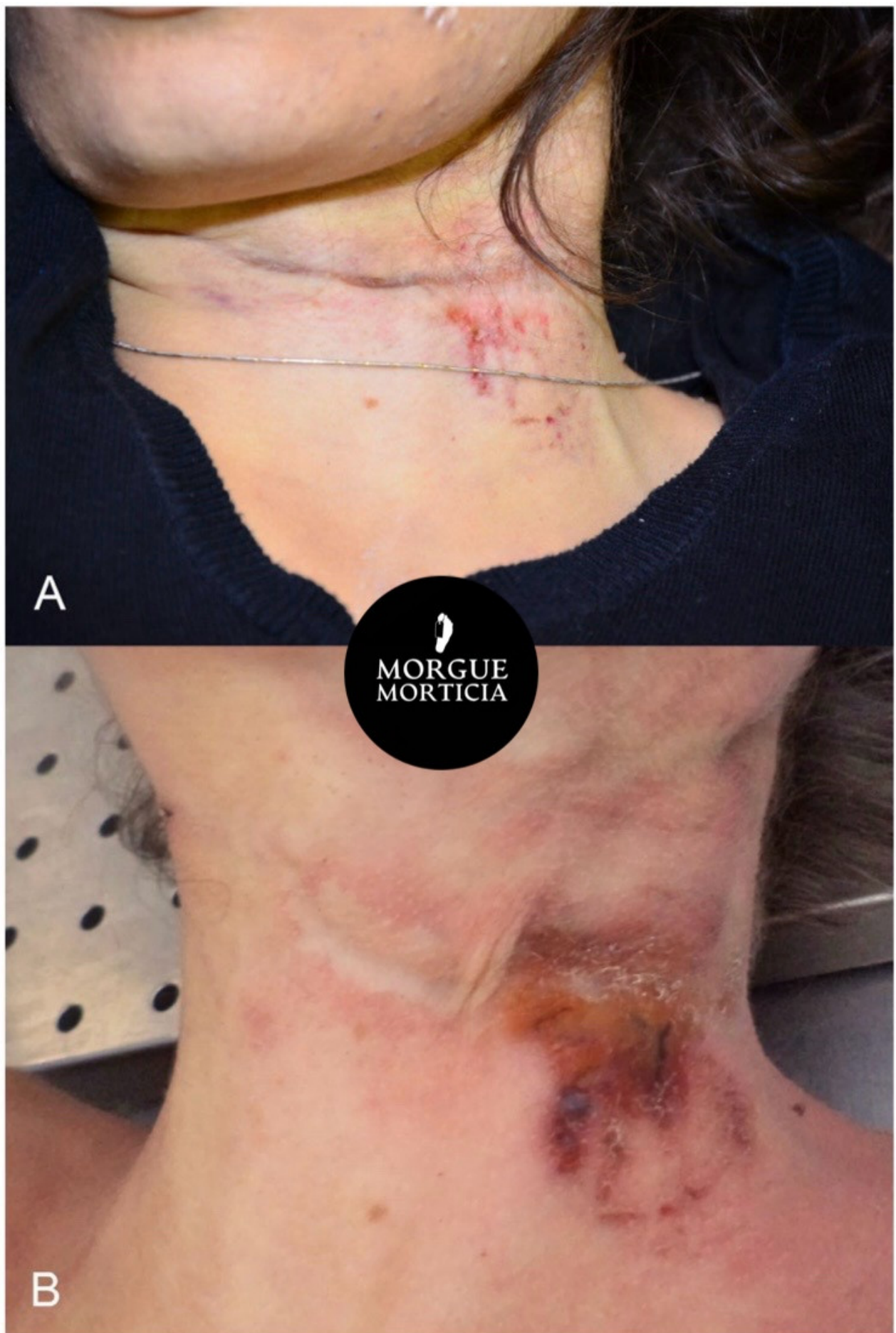

FIG. 2—(A) External injuries observed on the anterior neck at scene. (B) The same injuries at autopsy, after 3 days interval (Case 1).